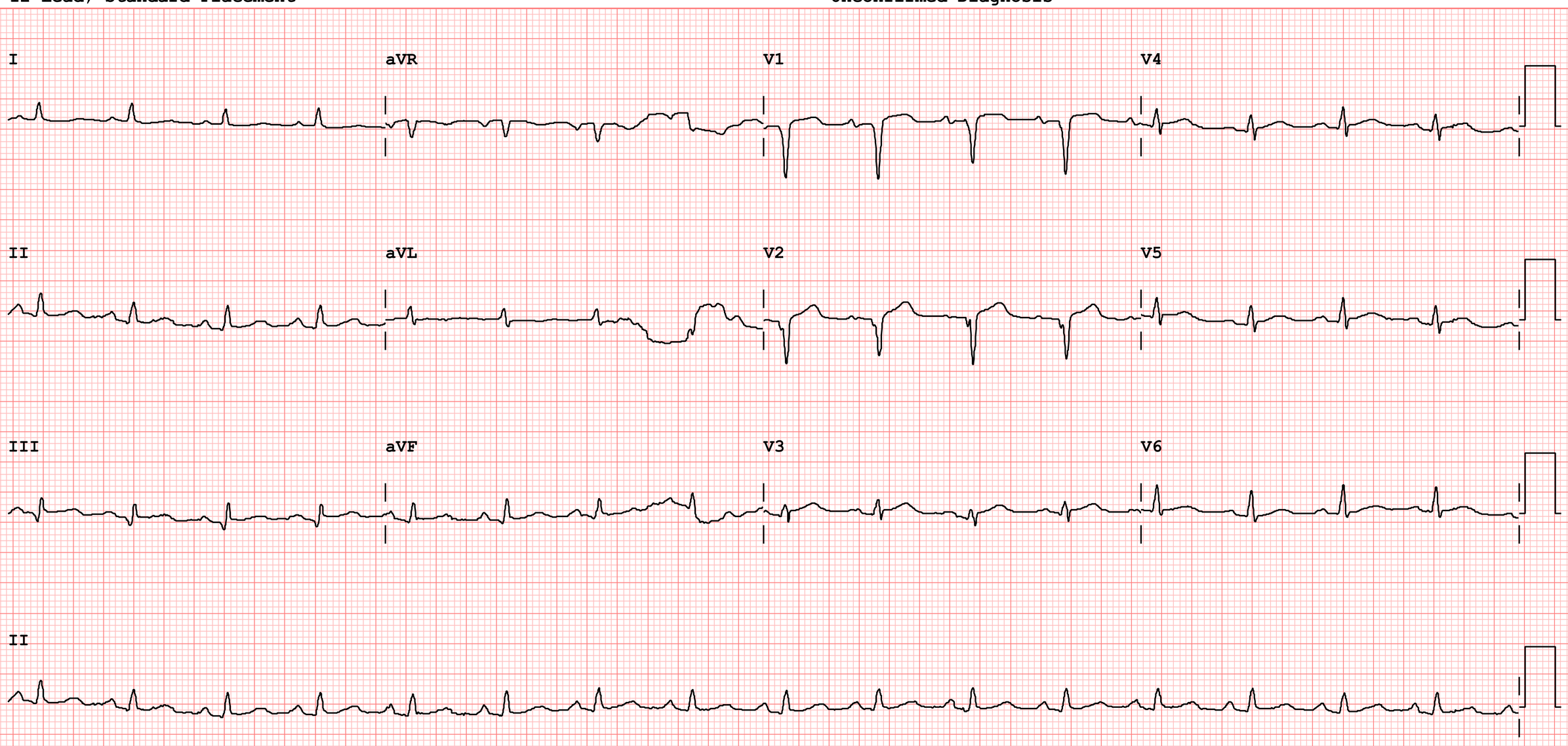
SHAIK KHAJAPASHA 31/07/2021 11:38:22

42 Years Male SRINIVASA HEART CENTRE,HNK,WGL.

Rate	97	. SINUS RHYTHM.....normal P axis, V-rate 50- 99
RR	619	. LOW VOLTAGE, EXTREMITY AND PRECORDIAL LEADS.....extremity<0.5mV, precordial<1.0mV
PR	158	. ANTEROSEPTAL INFARCT, OLD.....Q >40mS, V1-V2
QRSD	91	
QT	335	
QTcB	426	
QTcF	393	
--AXIS--		
P	72	
QRS	43	
T	64	

- ABNORMAL ECG -

12 Lead; Standard Placement Unconfirmed Diagnosis



Device: Speed: 25 mm/sec Limb: 10 mm/mV Chest: 10.0 mm/mV F 60~ 0.15-150 Hz 100B CL P?